

Measurement of Compartment Elasticity Using Pressure Related Ultrasound: A Method to Identify Patients with Potential Compartment Syndrome

Měření elasticity kompartmentu s použitím ultrazvukové tlakově závislé elastografie: metoda pro identifikaci pacientů s hrozícím kompartment syndromem

R. M. SELLEI¹, S. J. HINGMANN¹, P. KOBBE¹, C. WEBER¹, J. E. GRICE², F. ZIMMERMAN³,
S. JEROMIN³, A. GANSSLEN⁴, F. HILDEBRAND¹, H. C. PAPE¹

¹ Department of Orthopaedic Trauma, RWTH Aachen University Hospital, Aachen, Germany

² Department of Orthopaedics and Trauma, Queen Alexandra Hospital, Portsmouth, United Kingdom

³ Helmholtz-Institute for biomedical engineering, Chair of medical engineering, RWTH Aachen University, Aachen, Germany

⁴ Department of Orthopaedic Trauma, Klinikum der Stadt Wolfsburg, Wolfsburg, Germany

ABSTRACT

PURPOSE OF THE STUDY

Decision-making in treatment of an acute compartment syndrome is based on clinical assessment, supported by invasive monitoring. Thus, evolving compartment syndrome may require repeated pressure measurements. In suspected cases of potential compartment syndromes clinical assessment alone seems to be unreliable. The objective of this study was to investigate the feasibility of a non-invasive application estimating whole compartmental elasticity by ultrasound, which may improve accuracy of diagnostics.

MATERIAL AND METHODS

In an in-vitro model, using an artificial container simulating dimensions of the human anterior tibial compartment, intra-compartmental pressures (p) were raised subsequently up to 80 mm Hg by infusion of saline solution. The compartmental depth (mm) in the cross-section view was measured before and after manual probe compression (100 mm Hg) upon the surface resulting in a linear compartmental displacement (Δd). This was repeated at rising compartmental pressures. The resulting displacements were related to the corresponding intra-compartmental pressures simulated in our model. A hypothesized relationship between pressures related compartmental displacement and the elasticity at elevated compartment pressures was investigated.

RESULTS

With rising compartmental pressures, a non-linear, reciprocal proportional relation between the displacement (mm) and the intra-compartmental pressure (mm Hg) occurred. The Pearson's coefficient showed a high correlation ($r^2 = -0.960$). The intraobserver reliability value kappa resulted in a statistically high reliability ($\kappa = 0.840$). The inter-observer value indicated a fair reliability ($\kappa = 0.640$).

CONCLUSIONS

Our model reveals that a strong correlation between compartmental strain displacements assessed by ultrasound and the intra-compartmental pressure changes occurs. Further studies are required to prove whether this assessment is transferable to human muscle tissue. Determining the complete compartmental elasticity by ultrasound enhancement, this application may improve detection of early signs of potential compartment syndrome.

Key words: compartment syndrome, intra-compartmental pressure, non-invasive diagnostic, elasticity measurement, elastography.

This investigation and research project was supported by the START-Program of the faculty of medicine, RWTH Aachen University, Germany.

INTRODUCTION

Early and accurate diagnosis of acute compartment syndrome (ACS) is crucial for timing of fasciotomy. Delayed diagnosis is the most relevant determinant of poor and sometime devastating outcome (4, 12, 13, 20). The incidence of a compartment syndrome of the lower

limb associated with fracture and blunt trauma varies from 3 to 17% (16). Also, overlooked compartment syndrome is a major liability risk for the treating physician. Templeman et al. estimated the costs and lawsuits for awards after overlooked compartment syndrome at

\$ 280,000.00 each case (25). The transient state within the pathological pathways is difficult to detect and in unsure, imminent cases of ACS we tend to promote early fasciotomy. Therefore improvements of sensible and secure diagnostics are still needed and may help to avoid delayed or unnecessary treatment by surgery.

The pathophysiology of the compartment syndrome is well described (11, 12, 20, 29). Diagnosis of an ACS by clinical assessment of the soft-tissue swelling is the most important determinant to proceed to surgery. But daily clinical routine work suggests a weak reliability of manual palpation (22). Invasive pressure measurement continues to be the gold standard to objectify suspected ACS (29). However, non-invasive assessments potentially allow optimized monitoring (21). Over the last two decades non-invasive diagnostic principles have been implemented. Several authors showed promising results when investigating either the soft-tissue elasticity or the muscle perfusion. But their reliability and level of evidence have to be investigated (2, 3, 24). However, there is still a need for a reliable tool assessing the soft-tissue swelling to objectify the clinical findings.

Ultrasound elastography is introduced in the early 1990s (9, 17), which allows to differentiate the mechanical properties of tissue by qualitative visual or quantitative measurements (5). Over the last two decades this technique evolved into a real-time imaging of the distribution of tissue strain related to its elastic modulus. The most common technique of stress application is the strain (compression, real-time) ultrasound elastography (18). The low-frequency compression on the soft tissue (e.g. breast, abdominal organs, muscle) is usually applied manually with a hand-held B-mode transducer. The resulting axial tissue displacement or strain provokes different echo sets before and after compression, which is visualised by different colours. Thus ultrasound elastography provides information on relative tissue stiffness compared with the adjacent and surrounding tissue within the image section. There is limited data available on the use of real-time elastography for skeletal muscle (1, 15). Niitsu et al. recently described in a feasibility study in healthy volunteers the potential measurement of muscle hardness calculating the “strain ratio” by the relative elasticity of the biceps muscle compared to that of the reference before and after exercise (15). Whether this application can be used to determine compartment pressures in ACS has to be investigated.

Gershuni et al. determined the pressure-volume correlation of the tibial anterior compartment by ultrasound and demonstrated a volume increase of the compartment after exercise in the cross-section view (6). Rajasekaran et al. demonstrated a significant increase in muscle compartment thickness in patients with chronic exertional compartment syndrome compared with control subjects after exertion using ultrasound (19).

The described pressure-volume correlation of the muscle compartment implies a potential correlation of the pressure and the compartment elasticity. Aim of our study was to prove the feasibility of a pressure enhanced ultrasound measurement for noninvasive assessment of

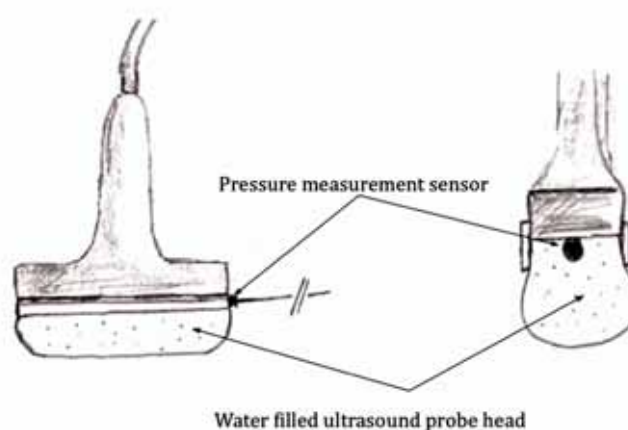

Fig. 1. The ultrasound probe connected with the water filled probe head containing the pressure sensitive measurement sensor.

decreasing compartment elasticity whilst rising compartmental pressures. We therefore hypothesize that there is a measurable correlation between compartment pressure and its elastic behaviour, which may be transferable in a model of compartment syndromes aiming at early detection of increased or rising intra-compartmental pressures.

MATERIAL AND METHODS

A brightness-mode (B-mode) ultrasonic linear probe cross-section view for soft tissue imaging of a commonly used unit (*Aloka SSD 1700*, Dynaview II, Tokyo, Japan) was enhanced by a pressure-measuring device connected to a probe head (Fig. 1). Therefore a pressure sensor was placed in the water filled cavity of the probe head and calibrated at barometric pressure. To investigate the relationship between the intra-compartmental pressure (ICP) and the linear compartment strain in the crosssection view (Δd), we built container, filled with water, simulating the dimensions of a human anterior tibial muscle compartment (30 cm x 6 cm). The walls are composed of compressed wood (thickness of 8 mm), whilst the bottom of the container was created by a perforated plastic tube. The muscle fascia was simulated by an ultrasound conducting PVC-film (polyvinyl-chloride foil characteristics: 1.2 mm thickness, 22–25 N/mm² tensile strength, 1.25–1.35 g/cm³ density). The pressure within this container was increased or decreased by an external water column, which was scaled to determine the pressure (Fig. 2a).

Measurement

The pressure sensitive transducer within the probe head determined the initiated manual low-frequency compression of the hand-held. Ultrasound images at 0 mm Hg and at 100 mm Hg probe pressure were taken. The thickness of the compartment (mm) corresponding the distance between the PVC-film and the bottom of the container was measured by using the ultrasound unit (Fig. 2b). The difference between these two measures (Δd) was correlated to the pressure within the container. Filling up the

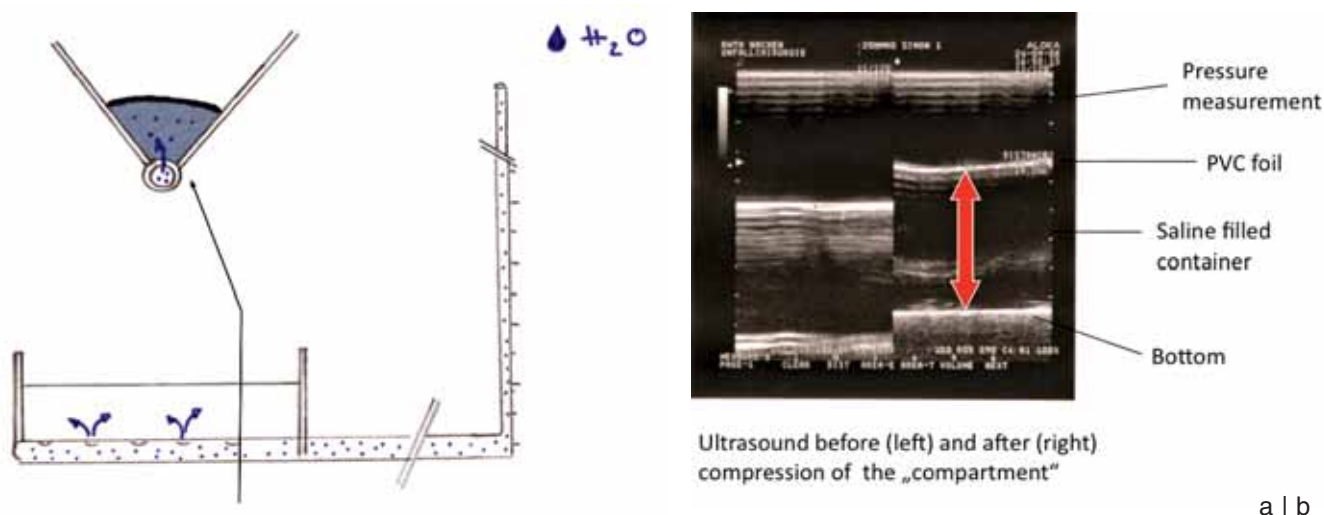

Fig. 2. In-vitro model mimicking the dimensions of a human anterior tibial compartment filled with water, simulating raising pressures (2a). Ultrasound cross-section view of the compartment model measuring the distance between the flexible foil (corresponding the fascia) and the compartment bottom (2b).

water column, the pressure in the compartment increased. Measurements were obtained without locking the influent tube to allow elusion of the water into the column, simulating an elastic behaviour. The measurements were assessed stepwise at every 5 mm Hg pressure increase. The results were figured in absolute and relative values.

Statistics

The Pearson's coefficient was determined to calculate the correlation between the simulated intra-compartmental pressure (p) and Δd . Additionally, the intra-observer reliability was tested with ten measurements at ICP of 15, 30 and 60 mm Hg each. Inter-observer reliability (inter-rater agreement) was evaluated with ten physicians using the device to measure Δd at the above mentioned ICP's. The reliability was calculated using the Cohen coefficient (κ). Further statistical analysis was performed (Wilcoxon test) to assess whether there was a significant difference of Δd between "normal" ICP (≤ 30 mm Hg) and elevated, "pathological" ICP (≥ 50 mm Hg). Hereby, we excluded the inconclusive pressure measurement between 30 and 50 mm Hg that imply re-evaluation. The probability level was set at $p < 0.05$. Statistical analyses were performed using MedCalc, version 11.3 (MedCalc Software, Belgium).

RESULTS

The in-vitro compartment model simulated an ICP between 0 mm Hg and 80 mm Hg. The assessment of the ultrasound cross-section view was used to measure Δd . Each measurement at a specific level of ICP was repeated six times. The over all correlation, calculated with the Pearson's correlation coefficient, revealed a value of $r^2 = -0.958$. The measurements and series were repeated to determine the reliability as described before. The model was free from any leakage at any the time of measurements. With rising compartmental pressures, an inversely proportional relation between Δd and p

occurred. The results are figured in absolute and relative values (Figs 3a, b). The intra-observer reliability, quantified with the Cohen coefficient kappa (κ), revealed a mean of $\kappa = 0.840$ ($n = 10$). This corresponds with a statistically very strong strength of agreement. Inter-observer reliability ($n = 10$) showed acceptable values ($\kappa = 0.640$). There was a statistically significant difference calculated between the Δd at pressures less than 30 mm Hg and greater than 50 mm Hg ($p < 0.005$) using the Wilcoxon test to rank these values (Table 1).

DISCUSSION

The invasive needle compartment pressure measurement remains the most valuable tool to assess and objectify elevated intra-compartmental pressures in uncertain cases. But its reliability, invasiveness, and interpretation of the thresholds have been discussed (23). Hence, there is still a need for a reliable tool supporting the physician's manual observation. Objectifying his interpretation of the affected compartment elasticity and its changes over time and several assessments may improve clinical diagnostics as well as avoid delayed surgery.

There is a close pressure-volume correlation described in the cross-section view of muscle compartments (6) and a significant increase in muscle compartment thickness was demonstrated (19). This pressure-volume correlation of the muscle compartment implies a close correlation between the pressure and the compartment elasticity. Thus, our hypothesis was that there is a potential measurable correlation between compartment pressure and its elastic behaviour. We therefore measured the elasticity of the compartment assessed by its strain behaviour. The applied manual standardized compression force caused a displacement (= strain), which was expressed by Δd (mm).

Our results show that pressure changes within the model revealed a measurable change of compartment strain. The use of ultrasound was feasible to detect the

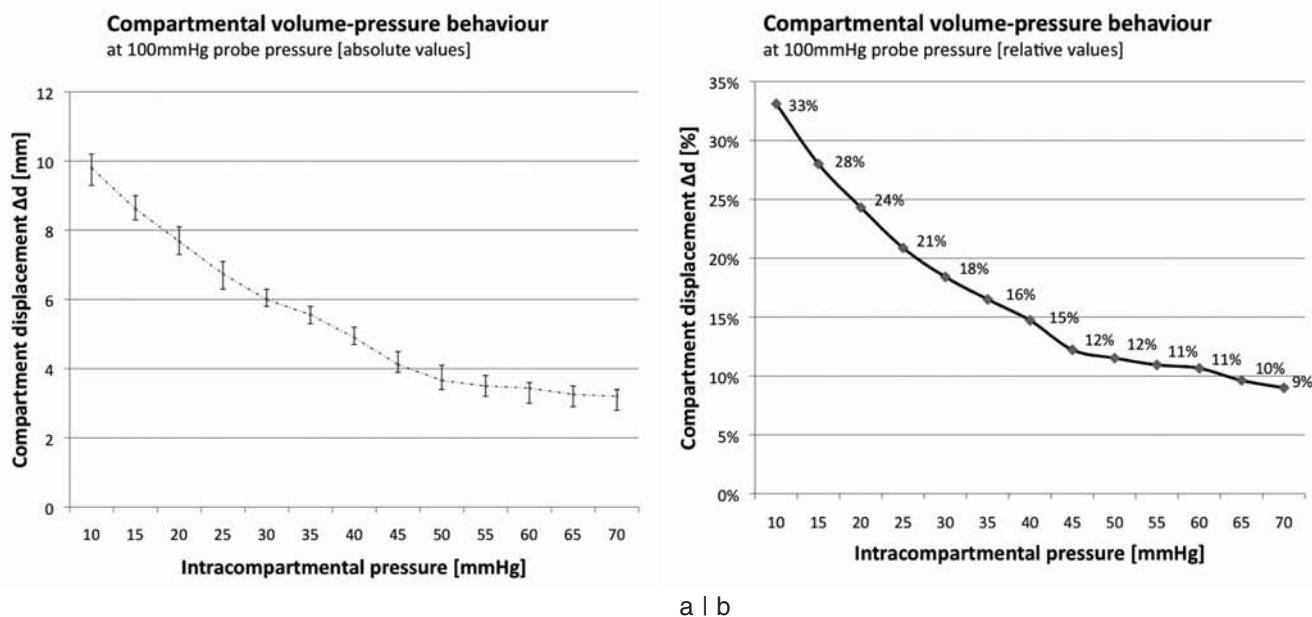

Fig. 3. Correlation between intra-compartmental pressure (p) and compartmental displacement (d) in the in-vitro model illustrated in absolute (3a) and relative values (3b).

Table 1. Displacement of the compartment (Δd) in cases of physiological (≤ 30 mm Hg) compared with pathological (≥ 50 mm Hg) pressures (using the Wilcoxon test)

Compartment	≤ 30 mm Hg mean values	≥ 50 mm Hg mean values	p-value
Real motion [mm]	7.44	3.54	0.001
Rel. motion [%]	24.85	10.71	0.003

whole compartmental displacements after pressure application of the observer with the hand-held probe. The ultrasound pressure probe provides reliable data when used repeatedly.

As far as we know, this is the first pressure related measurement with an ultrasound probe head to determine compartment pressure and its complete strain behaviour. There are important limitations of this study. Our in vitro model is an approximation of the human compartment size. The visco-elastic behaviour was simplified in our model. The size of the compartment volume was not changed, simulating interindividual discrepancy. Furthermore, the plastic foil does not have the natural elasticity of the human fascia, but seems to imitate its physical behaviour at different compartment pressures. Our model is not capable to tell anything about the clinical accuracy or reliability. It is unclear whether other factors such as compartment diameter, muscle tone, and surrounding tissue composition (subcutis size, adjacent bone surface, interosseous membrane) may confound these measurements. In summary a human subject model is needed to be more appropriate. However, the main purpose of our investigation was to test the feasibility of a simple but potentially useful technique, which may have a clinical use after further improvements.

The evidence of an improved accuracy in measuring the compartment elasticity is difficult to achieve. However, the demanded clinical relevance can neither be proven by an in-vitro model nor by a cadaver model in human subjects, simulating rising compartmental pressures. They all approximate the pathophysiology of compartment syndrome. The clinical relevance has to be shown in a prospective clinical trial comparing the clinical signs, the values of the invasive and non-invasive measurements.

We know that increased tissue pressure usually equilibrates throughout a muscle compartment (7, 10, 23). But localized areas of increased tissue pressure within a compartment also may cause irreversible damage to muscle (8). Trapped by the tight fascia the muscle compartment becomes a supposed homogeneous tube with rising pressures. Validating the soft-tissue and muscle firmness is one of the most important clinical finding when assessing the extremities in patients at risk of imminent or acute compartment syndrome (24, 26, 27). These findings used to be related to the elasticity of the whole compartment. The compartment firmness is a direct manifestation of increased ICP and is probably the earliest objective sign of a compartment syndrome (16). Thus, this should be recognised as an early parameter when changes in compartment elasticity occur. Assessing the elasticity (Young's Modulus) of muscle tissue itself is challenging because of its anisotropic visco-elastic behaviour influenced by its pretension (14). Therefore diagnostics of muscle elasticity by strain elastography (17) is a limited device to assess musculature and its pressure condition. But in cases of raised compartment pressures the elasticity of the whole compartment itself shows a clear correlation towards the compartmental pressures (6).

In literature there are innovative, non-invasive techniques proposed, aiming at improved assessment of soft-

tissue concerning diagnose of an ACS. Either the blood perfusion of the musculature (21) or the intra-compartmental pressure (2, 3) is in focus of these diagnostic devices. Their limitations vary in reliability, accuracy and feasibility. However, there is still a need for optimizing the diagnostics of soft-tissue elasticity, especially in uncertain cases of imminent compartment syndromes (28). A non-invasive, simple, and low-cost device based on imaging excluding the individual subcutis and differentiating hematoma vs. oedema may improve the accuracy of diagnostics and monitoring of imminent compartment syndromes of the limb. Our hypothesis was confirmed by the results and showed, that a strong correlation took place between the simulated compartmental pressures and the measured changes of the compartment depth before and after the manual compression. This behaviour reveals a potential use in non-invasive compartment monitoring.

CONCLUSIONS

We investigated the relation between rising pressure changes of a liquid filled compartment and the decrease of elasticity detected by reduced displacement (strain) of the compartment diameter by ultrasound. This feasibility study demonstrates a clear correlation between the intra-compartmental pressure and the “fascial” displacement. Despite the in-vitro conditions the accuracy of this method implemented in a cadaver study may result in a similar correlation. It may be transferable in a model of acute compartment syndromes aiming at early detection of increased compartmental pressures. However, “pressure related ultrasound” of the muscle compartments could help to identify and to monitor patients with potential compartment syndrome.

References

1. ARIJI, Y., KATSUMATA, A., HIRAIWA, Y., IZUMI, M., IIDA, Y., GOTO, M., SAKUMA, S., OGI, N., KURITA, K., ARIJI, E.: Use of sonographic elastography of the masseter muscles for optimizing massage pressure: a preliminary study. *J. Oral. Rehabil.*, 36: 627–635, 2009.
2. AROKOSKI, J., SURAKKA, J., OJALA, T., KOLARI, P., JURVELIN, J.: Feasibility of the use of a novel soft tissue stiffness meter. *Physiol. Meas.*, 26: 215–228, 2005.
3. DICKSON, K., SULLIVAN, M., STEINBERG, B., MYERS, L., ANDERSON, E. R., HARRIS, M.: Noninvasive measurement of compartment syndrome. *Orthopedics*, 26: 1215–1218, 2003.
4. Finkelstein, J., Hunter, G., Hu, R.: Lower limb compartment syndrome: course after delayed fasciotomy. *J. Trauma*, 40: 342–344, 1996.
5. GARRA, B.: Imaging and estimation of tissue elasticity by ultrasound. *Ultrasound Q.*, 23: 255–268, 2007.
6. GERSHUNI, D., GOSINK, B., HARGENS, A., GOULD, R., FORSYTHE, J., MUBARAK, S., AKESON, W.: Ultrasound evaluation of the anterior musculofascial compartment of the leg following exercise. *Clin. Orthop.*, 167: 185–190, 1982.
7. HECKMAN, M., WHITESIDES, T. E. JR., GREWE, S., JUDD, R., MILLER, M., LAWRENCE, J. H. 3rd: Histologic determination of the ischemic threshold of muscle in the canine compartment syndrome model. *J. Orthop. Trauma*, 7: 199–210, 1993.
8. HECKMAN, M., WHITESIDES, T. E. JR., GREWE, S., ROOKS, M.: Compartment pressure in association with closed tibial fractures. The relationship between tissue pressure, compartment, and the distance from the site of the fracture. *J. Bone Jt Surg.*, 76-A: 1285–1292, 1994.
9. LERNER, R., HUANG, S., PARKER, K.: “Sonoelasticity” images derived from ultrasound signals in mechanically vibrated tissues. *Ultrasound Med. Biol.*, 16: 231–239, 1990.
10. MATAVA, M., WHITESIDES, T. J. JR., SEILER, J. G. 3rd, HEWAN-LOWE, K., HUTTON, W.: Determination of the compartment pressure threshold of muscle ischemia in a canine model. *J. Trauma*, 37: 50–58, 1994.
11. MATSEN, F. A. 3rd: Compartmental syndrome. A unified concept. *Clin. Orthop.*, 113: 8–14, 1975.
12. MCQUEEN, M., CHRISTIE, J., COURT-BROWN, C.: Acute compartment syndrome in tibial diaphyseal fractures. *J. Bone Jt Surg.*, 78-B: 95–98, 1996.
13. MCQUEEN, M., GASTON, P., COURT-BROWN, C.: Acute compartment syndrome. Who is at risk? *J. Bone Jt Surg.*, 82-B: 200–203, 2000.
14. MURAYAMA, M., NOSAKA, K., YONEDA, T., MINAMITANI, K.: Changes in hardness of the human elbow flexor muscles after eccentric exercise. *Eur. J. Appl. Physiol.*, 82: 362–367, 2000.
15. NIITSU, M., MICHIZAKI, A., ENDO, A., TAKEI, H., YANAGISAWA, O.: Muscle hardness measurement by using ultrasound elastography: a feasibility study. *Acta Radiol.*, 52: 99–105, 2011.
16. OLSON, S., RHORER, A.: Orthopaedic trauma for the general orthopaedist: avoiding problems and pitfalls in treatment. *Clin. Orthop.*, 433: 30–37, 2005.
17. OPHIR, J., CESPEDES, I., PONNEKANTI, H., YAZDI, Y., LI, X.: Elastography: a quantitative method for imaging the elasticity of biological tissues. *Ultrason. Imaging*, 13: 111–134, 1991.
18. PARK, G., KWON, D.: Application of real-time sonoelastography in musculoskeletal diseases related to physical medicine and rehabilitation. *Am. J. Phys. Med. Rehabil.*, 90: 875–886, 2011.
19. RAJASEKARAN, S., BEAVIS, C., ALY, A., LESWICK, D.: The utility of ultrasound in detecting anterior compartment thickness changes in chronic exertional compartment syndrome: a pilot study. *Clin. J. Sport Med.*, 23: 305–311, 2013.
20. RORABECK, C.: The treatment of compartment syndromes of the leg. *J. Bone Jt Surg.*, 66-B: 93–97, 1984.
21. SHADGAN, B., MENON, M., O'BRIEN, P., REID, W.: Diagnostic techniques in acute compartment syndrome of the leg. *J. Orthop. Trauma*, 22: 581–587, 2008.
22. SHULER, F., DIETZ, M.: Physicians' ability to manually detect isolated elevations in leg intracompartmental pressure. *J. Bone Jt Surg.*, 92-A: 361–367, 2010.
23. SHULER, M., REISMAN, W., KINSEY, T., WHITESIDES, T. J., HAMMERBERG, E., DAVILA, M., MOORE, T.: Correlation between muscle oxygenation and compartment pressures in acute compartment syndrome of the leg. *J. Bone Jt Surg.*, 92-A: 863–870, 2010.
24. STEINBERG, B.: Evaluation of limb compartments with increased interstitial pressure. An improved noninvasive method for determining quantitative hardness. *J. Biomech.*, 38: 1629–1635, 2005.
25. TEMPLEMAN, D., LANGE, R., HARMS, B.: Lower-extremity compartment syndromes associated with use of pneumatic anti-shock garments. *J. Trauma*, 27: 79–81, 1987.
26. TIWARI, A., HAQ, A., MYINT, F., HAMILTON, G.: Acute compartment syndromes. *Br. J. Surg.*, 89: 397–412, 2002.
27. TZIOUPIS, C., COX, G., GIANNOUDIS, P.: Acute compartment syndrome of the lower extremity: an update. *Orthopaedics Trauma*, 23: 433–440, 2009.
28. ULMER, T.: The clinical diagnosis of compartment syndrome of the lower leg are clinical findings predictive of the disorder? *J. Orthop. Trauma*, 16: 572–577, 2002.
29. WHITESIDES, T. J., HANEY, T., HARADA, H., HOLMES, H., MORIMOTO, K.: A simple method for tissue pressure determination. *Arch. Surg.*, 110: 1311–1313, 1975.

Corresponding author:

Richard Martin Sellei
Department of Orthopaedic Trauma
RWTH Aachen University Hospital
Pauwelsstraße 30
52074 Aachen, Germany
E-mail: unfallchirurgie@ukaachen.de